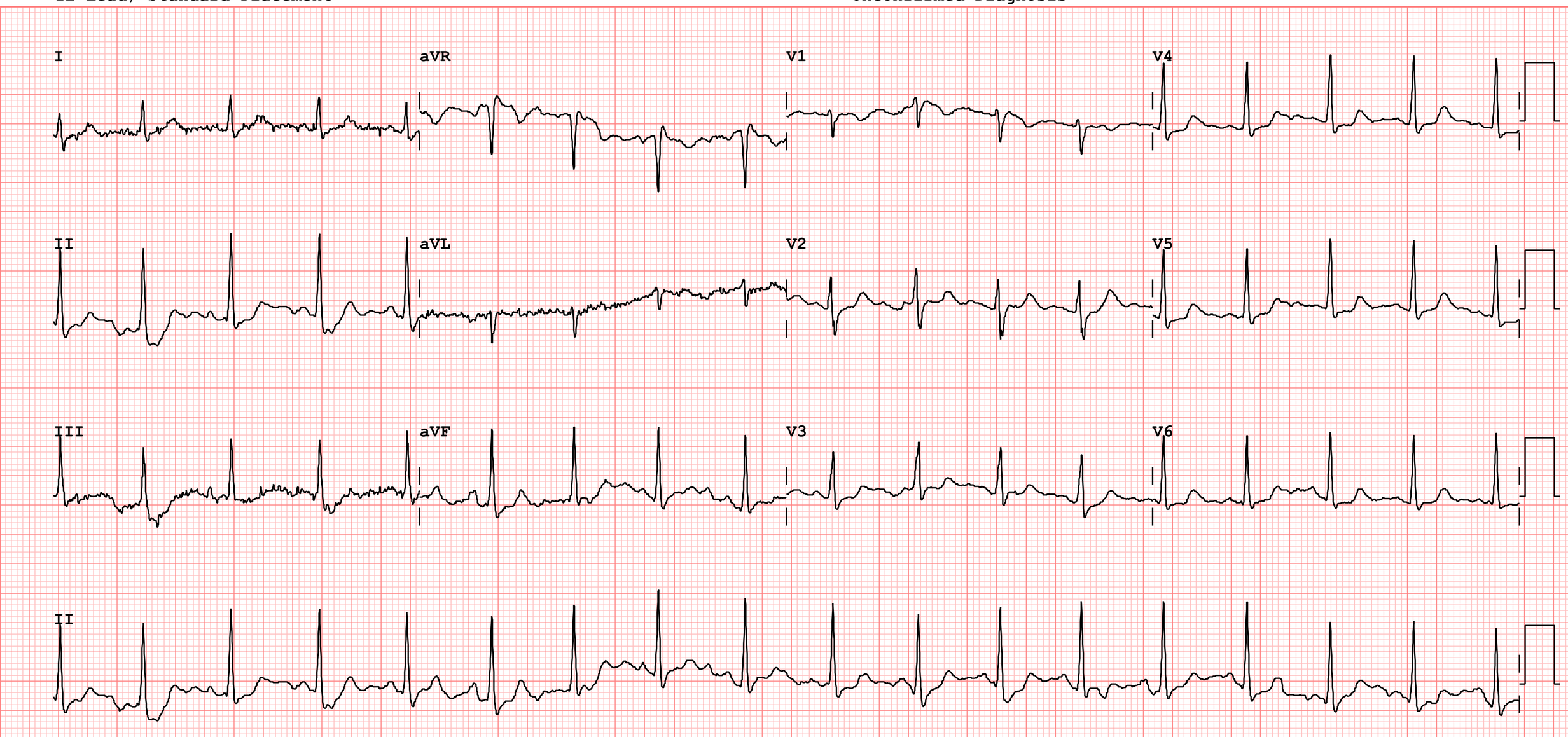
ANKALA GAYATRI 15/07/2021 14:11:06

40 Years Female SRINIVASA HEART CENTRE,HNK,WGL.

Rate	104	. SINUS TACHYCARDIA.....rate> 99
RR	577	. VENTRICULAR PREMATURE COMPLEX.....V complex w/ short R-R interval
PR	119	. ABERRANT CONDUCTION OF SV COMPLEX(ES).....aberrant shape, PR 80-220
QRSD	101	. BORDERLINE ST DEPRESSION, INFERIOR LEADS.....ST <-0.07mV, II III aVF
QT	326	. MINIMAL ST ELEVATION, LATERAL LEADS.....ST >0.06mV, I aVL V5 V6
QTcB	429	
QTcF	392	
--AXIS--		
P	47	
QRS	70	
T	14	

- BORDERLINE ECG -

12 Lead; Standard Placement Unconfirmed Diagnosis



Device: Speed: 25 mm/sec Limb: 10 mm/mV Chest: 10.0 mm/mV F 60~ 0.15-150 Hz 100B CL P?